

A Multidisciplinary
Approach to Perinatal
Cardiology
Volume 2

A Multidisciplinary Approach to Perinatal Cardiology Volume 2

Edited by

P. Syamasundar Rao,
Dharmapuri Vidyasagar

Cambridge
Scholars
Publishing



A Multidisciplinary Approach to Perinatal Cardiology Volume 2

Edited by P. Syamasundar Rao and Dharmapuri Vidyasagar

This book first published 2021

Cambridge Scholars Publishing

Lady Stephenson Library, Newcastle upon Tyne, NE6 2PA, UK

British Library Cataloguing in Publication Data

A catalogue record for this book is available from the British Library

Copyright © 2021 by P. Syamasundar Rao, Dharmapuri Vidyasagar
and contributors

All rights for this book reserved. No part of this book may be reproduced,
stored in a retrieval system, or transmitted, in any form or by any means,
electronic, mechanical, photocopying, recording or otherwise, without
the prior permission of the copyright owner.

ISBN (10): 1-5275-6744-3

ISBN (13): 978-1-5275-6744-3

Dedicated to my wife, Hymavathi, for her continued support of my academic activities for more than five decades; to my children, Vijay, Madhavi, and Radhika, for enduring and gracefully excusing my absences because of my academic vagaries; and to my grandchildren, Meghana, Anjali, and Rhea, our future!

PSR

Dedicated to my wife, Nagamani, for her continued professional and personal support through the last 50 years of my academic career; to my children, Sahana, Sadhana, and Sanjay, who have been a source of intellectual stimulation; and to my grandchildren, Kavi, Anika, and Maia, sources of joy!

DVS

CONTENTS

Contributing Authors	xiii
Preface to the Current Edition	xx
<i>P. Syamasundar Rao and Dharmapuri Vidyasagar</i>	
Foreword to the First Edition.....	xxii
<i>William B. Strong</i>	
Preface to the First Edition	xxiv
<i>P. Syamasundar Rao and Dharmapuri Vidyasagar</i>	
Acknowledgements	xxvii
<i>P. Syamasundar Rao</i>	

Volume 1

Section I - Perinatal Circulation

Chapter 1	2
Perinatal Circulatory Physiology	
<i>P. Syamasundar Rao</i>	
Chapter 2	19
Role of Perinatal Circulatory Physiology in the Clinical Manifestations and Management of Neonatal Heart Disease	
<i>P. Syamasundar Rao</i>	

Section II - The Fetus

Chapter 3	44
Embryology of the Heart	
<i>Gurur Biliciler-Denktaş, Duraisamy Balaguru, and P. Syamasundar Rao</i>	

Chapter 4	60
Fetal Echocardiography – Part I	
<i>Gurur Biliciler-Denktaş and Nazire Özcelik</i>	
Chapter 5	96
Fetal Echocardiography – Part II – Congenital Heart Defects and Their Management	
<i>Nazire Özcelik, Arpit K. Agarwal, and Monesha Gupta</i>	
Chapter 6	154
Prenatal Screening of Congenital Heart Disease	
<i>Arpit K. Agarwal, Chetan Sharma, Durga P. Naidu, Jennie Zarasvand, and Monesha Gupta</i>	
Chapter 7	172
Fetal Arrhythmias	
<i>Nazire Özcelik and Gurur Biliciler-Denktaş</i>	
Section III - Ethics	
Chapter 8	206
Ethical Issues in Managing Fetal and Neonatal Cardiac Lesions	
<i>Steven R. Leuthner</i>	
Section IV - Changes in Oxygen Saturations at Birth and Pulse Oximetry Screening	
Chapter 9	232
Changes in Oxygen Saturations during the First Few Minutes of Life in the Delivery Room	
<i>Manisha Bhandankar and Dharmapuri Vidyasagar</i>	
Chapter 10	256
Pulse Oximetry Screening for Detecting Congenital Heart Defects in the Newborn	
<i>Dharmapuri Vidyasagar and Nagamani Beligere</i>	

Section V - Diagnosis and Management

Chapter 11	284
An Approach to the Diagnosis of Cyanotic Neonates for the Primary Care Provider	
<i>P. Syamasundar Rao</i>	
Chapter 12	303
Echocardiographic Evaluation of Neonates with Suspected Heart Disease	
<i>P. Syamasundar Rao</i>	
Chapter 13	390
Role of Magnetic Resonance Imaging and Computed Tomography in the Evaluation of Heart Disease in Neonates	
<i>Siddharth P. Jadhav, MD, Arpan R. Doshi, MD, Prakash Masand MD, and Monesha Gupta, MD</i>	
Chapter 14	426
Principles of Management of the Neonate with Congenital Heart Disease	
<i>P. Syamasundar Rao</i>	
Chapter 15	447
Neonatal Cardiac Emergencies: Management Strategies	
<i>P. Syamasundar Rao</i>	
Chapter 16	464
Genetics of Congenital Heart Disease	
<i>Joseph W. Ray and Hope Northrup</i>	
Chapter 17	516
Persistent Pulmonary Hypertension of the Newborn: Pathophysiology and Management	
<i>Emily A. Callan, Adeleye J. Afolayan, and Girija G. Konduri</i>	
Chapter 18	562
Neonatal Rhythm and Dysrhythmias	
<i>Mohammed T. Numan</i>	
Chapter 19	586
Single Ventricle Physiology	
<i>Tharakanatha R. Yarrabolu and William I. Douglas</i>	

Chapter 20	616
Catheter Interventions in the Neonate	
<i>P. Syamasundar Rao</i>	
Chapter 21	717
In Utero Intervention for Severe Congenital Heart Disease	
<i>Alexander Kovacevic and Helena M. Gardiner</i>	
Chapter 22	743
Surfactant Therapy and Neonatal Hemodynamics	
<i>Rangasamy Ramanathan</i>	

Volume 2

Chapter 23	1
Anesthesia for the Neonate with Congenital Heart Disease	
<i>Nischal K. Gautam, Richard Hubbard</i>	
Chapter 24A	21
Cardiac Surgery in the Neonate	
<i>Christopher E. Greenleaf, Jorge D. Salazar, and William I. Douglas</i>	
Chapter 24B.....	51
Cardiac Transplantation in Neonates and Infants	
<i>Avichal Aggarwal, MD</i>	
Chapter 25	76
Insights into Biventricular Repair and Biventricular Conversion of Hearts with Hypoplastic Left Heart Structures	
<i>Antonia Schulz, Christopher Baird, Sitaram Emani, Meena Nathan</i>	
Chapter 26	96
Perioperative Care of Newborn with Critical Heart Disease	
<i>Duraisamy Balaguru</i>	
Chapter 27	140
Feeding Strategies in Neonates with Severe Congenital Heart Disease with Comments on Necrotizing Enterocolitis	
<i>Girija Natarajan</i>	

Section VI - Individual Cardiac Defects

Chapter 28	160
Transposition of the Great Arteries	
<i>P. Syamasundar Rao</i>	
Chapter 29	192
Tetralogy of Fallot	
<i>Srilatha Alapati and P. Syamasundar Rao</i>	
Chapter 30	240
Tricuspid Atresia	
<i>P. Syamasundar Rao</i>	
Chapter 31	278
Total Anomalous Pulmonary Venous Connection	
<i>Claudeen Whitfield and P. Syamasundar Rao</i>	
Chapter 32	298
Truncus Arteriosus	
<i>Duraisamy Balaguru and P. Syamasundar Rao</i>	
Chapter 33	315
Hypoplastic Left Heart Syndrome	
<i>P. Syamasundar Rao and Srilatha Alapati</i>	
Chapter 34	356
Pulmonary Atresia with Intact Ventricular Septum	
<i>Duraisamy Balaguru and P. Syamasundar Rao</i>	
Chapter 35	380
Ebstein's Anomaly of the Tricuspid Valve	
<i>Duraisamy Balaguru and P. Syamasundar Rao</i>	
Chapter 36	401
Cardiac Malpositions including Heterotaxy Syndromes	
<i>P. Syamasundar Rao</i>	

Chapter 37	438
Other Cyanotic Heart Defects in the Neonate	
<i>P. Syamasundar Rao</i>	
Chapter 38	476
Coarctation of the Aorta	
<i>P. Syamasundar Rao</i>	
Chapter 39	500
Patent Ductus Arteriosus in the Premature Infant	
<i>Rama Bhat</i>	
Supplement to Chapter 39	524
Selected Aspects of Patent Ductus Arteriosus in the Premature	
<i>P. Syamasundar Rao</i>	
Chapter 40	562
Other Acyanotic Heart Defects Presenting in the Neonate	
<i>P. Syamasundar Rao</i>	
Section VII - Cardiomyopathies	
Chapter 41	608
Neonatal Cardiomyopathies	
<i>Mousumi Moulik</i>	
Section VIII - Hypertension	
Chapter 42	670
Systemic Hypertension in the Premature and the Term Neonate	
<i>Harinder R. Singh, Jesse W. Lee, and Monesha Gupta</i>	
Section IX - Conclusions	
Chapter 43	686
Summary and Conclusions	
<i>P. Syamasundar Rao</i>	

CONTRIBUTING AUTHORS

Adeleye J. Afolayan, MD

Assistant Professor of Pediatrics, Division of Neonatology, Department of Pediatrics, Medical College of Wisconsin, Children's Wisconsin, Milwaukee, Wisconsin
aafolaya@mcw.edu

Arpit K. Agarwal, MD

Assistant Professor of Pediatrics, Department of Pediatric Cardiology, Baylor College of Medicine, Children's Hospital of San Antonio, San Antonio, Texas
arpit.agarwal@bcm.edu

Avichal Aggarwal, MD

Associate Professor of Pediatrics, Medical Director, Pediatric Heart Failure and Transplant Program, University of Texas at Houston, McGovern Medical School, Children's Memorial Hermann Hospital, Houston, Texas.
Avichal.Agarwal@uth.tmc.edu

Srilatha Alapati, MD

Associate Professor of Pediatrics, Division of Pediatric Cardiology, Texas Tech Health Sciences Center, Amarillo, Texas
docsrilatha@yahoo.com

Christopher Baird, MD.

Associate in Cardiac Surgery, Department of Cardiac Surgery, Boston Children's Hospital, Associate Professor of Surgery, Harvard Medical School, Boston, MA
Chris.Baird@cardio.chboston.org

Duraisamy Balaguru, MD

Formerly Professor of Pediatrics, University of Texas at Houston, McGovern Medical School, Children's Memorial Hermann Hospital, Houston, Texas. Currently Division of Pediatric/Congenital Cardiology, Massachusetts General Hospital, Harvard Medical School, Boston, MA

dbalaguru@mgh.harvard.edu; dbalaguru@gmail.com

Nagamani Beligere, MD, MPH

Associate Professor of Pediatrics, Department of Pediatrics, University of Illinois at Chicago, Chicago, Illinois
beligeren@yahoo.com

Manisha Bhandankar, MD, PhD, MRCPCH

Professor of Pediatrics, KAHER's JN Medical College, Belgaum, KA, India.
manisha.bhandankar1970@gmail.com

Rama Bhat, MD

Professor Emeritus, University of Illinois at Chicago, Chicago, Illinois
ramabhat.72@gmail.com

Gurur Biliciler-Denktaş, MD, FACC, FASE

Professor of Pediatrics, Director, Pediatric Advanced Non-Invasive Cardiac Imaging/Echocardiography Laboratory, Program Director, Pediatric Advanced Non-Invasive Cardiac Imaging, University of Texas at Houston, McGovern Medical School, Houston, Texas
Gurur.Biliciler-Denktaş@uth.tmc.edu

Emily A. Callan, MD

Fellow in Neonatal-Perinatal Medicine, Medical College of Wisconsin, Children's Wisconsin, Milwaukee, Wisconsin
ecallan@mcw.edu

Arpan R. Doshi, MD

Children's Cardiology Associates, Mednax, Inc., Houston, Texas
dr.arpan@gmail.com

William I. Douglas, MD

Professor of Surgery, University of Missouri-Kansas City School of Medicine; Children's Mercy Hospital, Kansas City, Missouri, Clinical Professor of Cardiovascular Surgery, University of Kansas School of Medicine, Kansas City, Kansas
widouglas@cmh.edu

Sitaram Emani, MD

Associate in Cardiac Surgery, Department of Cardiac Surgery, Boston Children's Hospital, Associate Professor of Surgery, Harvard Medical School, Boston, MA

Sitaram.Emani@cardio.chboston.org

Helena M. Gardiner, PhD, MD, FRCP, FRCPCH, DCH

Formerly Professor Obstetrics and Gynaecology, Co-Director Fetal Cardiology Program, The Fetal Center at Children's Memorial Hermann Hospital, UT Health McGovern Medical School, Houston, Texas

hmgardmd@gmail.com

Nischal K. Gautam, MD

Associate Professor of Anesthesiology, Director of Pediatric Cardiovascular Anesthesia, Department of Anesthesiology, University of Texas at Houston, McGovern Medical School, Staff Anesthesiologist, Children's Memorial Hermann Hospital, Houston, Texas

Nischal.K.Gautam@uth.tmc.edu

Christopher E. Greenleaf, MD, MBA

Assistant Professor of Surgery, University of Texas at Houston McGovern Medical School, Pediatric & Congenital Cardiac Surgery, Children's Memorial Hermann Hospital, Houston, Texas

Christopher.E.Greenleaf@uth.tmc.edu

Monesha Gupta, MD, FAAP, FACC, FASE

Professor, Baylor College of Medicine, Director of Fetal Cardiology, Children's Hospital of San Antonio, San Antonio, Texas

monesha.gupta@bcm.edu; monesha.gupta@christushealth.org

Richard Hubbard, MD

Assistant Professor, Division of Pediatric Cardiac Anesthesia, Department of Anesthesiology, University of Texas at Houston, McGovern Medical School, Staff Anesthesiologist, Children's Memorial Hermann Hospital, Houston, Texas

Richard.Hubbard@uth.tmc.edu

Siddharth P. Jadhav, MD

Associate Professor of Radiology, Associate Program Director of Pediatric Cardiac Imaging Fellowship, Department of Pediatric Radiology, Texas Children's Hospital, Baylor College of Medicine, Houston, Texas
spjadhav@texaschildrens.org; Jadhav@bcm.edu;

Girija G. Konduri, MD

Professor of Pediatrics, Department of Pediatrics, Medical College of Wisconsin, Director of Neonatology & Director of Fellowship Program in Neonatal-Perinatal Medicine, Children's Wisconsin, Milwaukee, Wisconsin
gkonduri@mcw.edu

Alexander Kovacevic, MD

Consultant Pediatric Cardiologist, Fetal Cardiology, Department of Pediatric and Congenital Cardiology, Heidelberg University Hospital, Heidelberg, Germany
Alexander.Kovacevic@med.uni-heidelberg.de

Jesse W. Lee, MD

Assistant Professor of Pediatrics, Department of Pediatric Cardiology, Baylor College of Medicine, Children's Hospital of San Antonio, San Antonio, Texas
jesse.lee@bcm.edu

Steven R. Leuthner, MD, MA

Professor of Pediatrics, Division of Neonatology, Professor of Bioethics, Center for Bioethics and Medical Humanities, Medical College of Wisconsin, Physician Leader in Fetal Concerns Center of Wisconsin, Children's Wisconsin, Milwaukee, Wisconsin
sleuthne@mcw.edu

Prakash M. Masand, MBBS, MD

Division Chief, Body, Cardiovascular & Adult Imaging, Department of Radiology, Texas Children's Hospital, Associate Professor, Radiology & Pediatrics, Baylor College of Medicine, Houston, Texas
pmasand@bcm.edu

Mousumi Moulik, MD

Assistant Professor of Pediatrics, University of Pittsburgh School of Medicine, Director, Pediatric Cardiovascular Genetics Clinic, UPMC Children's Hospital of Pittsburgh, Pittsburgh, Pennsylvania
mousumi.moulik@chp.edu

Durga P. Naidu, MD

Children's Heart Clinic of Louisiana, Lafayette, Louisiana
drdurga2001@gmail.com

Girija Natarajan, MD

Professor, Division of Neonatology, Wayne State University, Medical Director, NICU and Co-Chief, Clinical Operations and Education, Children's Hospital of Michigan, Detroit, Michigan
gnatara@med.wayne.edu

Meena Nathan, MD, MPH, FRCS

Associate in Cardiac Surgery, Department of Cardiac Surgery, Boston Children's Hospital, Assistant Professor of Surgery, Harvard Medical School, Boston, MA.
meena.nathan@cardio.chboston.org; meena.nathan@gmail.com

Hope Northrup, MD

Professor, Department of Pediatrics, Director, Division of Medical Genetics, McGovern Medical School, The University of Texas Health Science Center at Houston, Houston, Texas
Hope.Northrup@uth.tmc.edu

Mohammed T. Numan, MD

Professor of Pediatrics, Director, Pediatric Electrophysiology Service, University of Texas at Houston, McGovern Medical School, Children's Memorial Hermann Hospital, Houston, Texas
Mohammed.T.Numan@uth.tmc.edu

Nazire Ozcelik, MD, FACC, FAAP

Pediatric Cardiologist, Noninvasive Cardiac Imaging (Fetal Echocardiography and Cardiac Magnetic Resonance Imaging), Driscoll Children's Hospital, Corpus Christi, Texas
Nazire.ozcelik@dchstx.org

Rangasamy Ramanathan, MD

Professor of Pediatrics, Keck School of Medicine of University of Southern California, Division Chief and Director, NICU & Fellowship Program, LAC/USC Medical Center, Good Samaritan Hospital, Los Angeles, California
ramanath@usc.edu

P. Syamasundar Rao, MD, DCH, FAAP, FACC, FSCAI

Professor of Pediatrics & Medicine, Emeritus Chief of Pediatric Cardiology, University of Texas at Houston McGovern Medical School, Children's Memorial Hermann Hospital, Houston, Texas.
P.Syamasundar.Rao@uth.tmc.edu; srao.patnana@yahoo.com

Joseph W. Ray, MD

Assistant Professor, Department of Pediatrics, Director, Division of Medical Genetics, University of Texas Medical Branch, Galveston, Texas
jwray@utmb.edu

Jorge D. Salazar, MD

Professor of Surgery, University of Texas at Houston McGovern Medical School, Director, Pediatric & Congenital Cardiac Surgery, Children's Memorial Hermann Hospital, Houston, Texas
Jorge.D.Salazar@uth.tmc.edu

Antonia Schulz, MD

Congenital Cardiac Surgery Fellow, Department of Cardiac Surgery, Boston Children's Hospital, Boston, MA
antonia.schulz@web.de

Chetan Sharma, MD

Assistant Professor of Pediatrics, Department of Pediatric Cardiology, Baylor College of Medicine, Children's Hospital of San Antonio, San Antonio, Texas
chetan.sharma@bcm.edu

Harinder R. Singh, MD, FHRS, CEPS-P, CCDS

Associate Professor of Pediatrics, Section Chief, Pediatric Cardiology, Baylor College of Medicine, Children's Hospital of San Antonio, San Antonio, Texas
Harinder.singh@bcm.edu

William B. Strong, MD

Emeritus L.H. Charbonnier Endowed Chair of Pediatrics, Former Chief,
Division of Pediatric Cardiology, Cofounder and Director of the Georgia
Prevention Institute, Medical College of Georgia, Founding Director of the
Center for Bioethics and Health Policy of the Institute of Public and
Preventive Health of Augusta University, Augusta Georgia
wstrong003@comcast.net

Dharmapuri Vidyasagar, MD, MSc, FAAP, FCCM, PhD (Hon)

Emeritus Professor of Pediatrics, Division of Neonatology, University of the
Illinois at Chicago, Chicago, Illinois
dvsagarmd@yahoo.com

Claudeen K. Whitfield, MB,BS

Clinical Assistant Professor, University of Toledo, Promedica Toledo
Children's Hospital Faculty, Toledo Children's Heart Center, Toledo,
Ohio
claudeenscott@yahoo.com

Tharakanatha R. Yarrabolu, MD

Interventional Pediatric Cardiologist, Driscoll Children's Hospital, Corpus
Christi, Texas
Tharakyarrabolu@gmail.com

Jennie Zarasvand, RDCS

Pediatric Echocardiography Laboratory, Children's Memorial Hermann
Hospital, Houston, Texas
Jennie.Zarasvand@memorialhermann.org

PREFACE TO THE CURRENT EDITION

Developments such as the early detection of neonates with serious heart disease and their rapid transport to tertiary care centers, availability of highly sensitive noninvasive diagnostic tools, advances in neonatal care and anesthesia, progress in transcatheter interventional procedures, and extension of complicated surgical procedures to the neonate and young infant have advanced to such a degree that almost all congenital cardiac defects can be diagnosed and “corrected”. Defects that cannot be corrected can be effectively palliated. Cardiac defects that were once fatal in infancy are now treatable and patients are surviving into adulthood. The last five decades have seen a great many advances, as mentioned above, resulting in the increased survival of infants with congenital cardiac lesions. These advances occurred not only in the specialties of pediatric cardiology and pediatric cardiovascular surgery but also in several other disciplines such as neonatology, perinatology, interventional pediatric cardiology, and ultrasonography.

Over the last several years we have organized lectures to Pediatric Residents and Pediatric Cardiology, Neonatology, and Pediatric Intensive Care Fellows on prenatal and neonatal cardiac issues. Some of these presentations have been written up as reviews in publications such as *Neonatology Today* and *Congenital Cardiology Today*. The initial intent was to bring these together into a book format so that the material becomes available to all trainees and practitioners in Pediatric Cardiology, Neonatology and Pediatric Intensive Care. This resulted in the publication of a booklet entitled “Perinatal Cardiology for the Neonatologist” (Figure, left) for local distribution in 2011 and the book “Perinatal Cardiology: A Multidisciplinary Approach” (Figure, right) in 2015 for worldwide availability. These books and their contents were conceived in 2010 and some of the chapters were written in 2010 and 2011. However, the majority of chapters were written in 2013 and early 2014. Over these six to nine years, a number of advances in diagnostic studies, management concepts, methods of transcatheter intervention in the neonate, premature infant and fetus and concepts and methods of neonatal surgery, as well in anesthetic and post-operative management, have occurred. The purpose of this book, in addition to maintaining the objectives of the first book, is to

update and bring together the alluded advances to the attention of the reader.



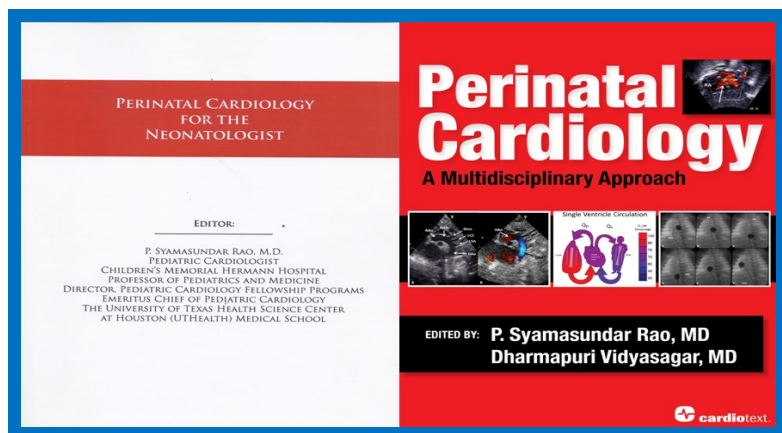

This book attempts to bring the readers up-to-date evidence-based information in three major areas of neonatology and prenatal and neonatal cardiology. First, it provides an overview of the advances in the disciplines of Neonatology, Prenatal and Neonatal Cardiology, and Neonatal Cardiac Surgery in making early diagnosis and offering treatment options. Second, it describes the concept of a multidisciplinary approach to managing infants with congenital cardiac lesions. It provides evidence-based therapeutic approaches to successfully treating the fetus and the newborn with important neonatal issues and congenital cardiac lesions. Finally, it updates the authors' book on Perinatal Cardiology published in early 2015. Because of the large amount of material, the book is divided into two volumes.

*P. Syamasundar Rao
Dharmapuri Vidyasagar*

FOREWORD BY WILLIAM B. STRONG FOR THE FIRST EDITION

Pediatric cardiology has progressed as clinicians and scientists have had dreams of how it might be advanced. As advances in technology and miniaturization have occurred, clinicians have been able to apply their knowledge and skills to make the dreams reality. However, the technology would not have developed unless there were individuals capable of mastering it and courageous enough to apply it to the appropriate clinical situations. My forty-plus-year association with Dr. Syam Rao has provided me a great deal of opportunity to observe his mastery of new technologies, from M-mode echocardiography in the mid-1970s to the embracing of in the field of interventional pediatric cardiology in the latter years of the 20th century, in which he became a leader.

Dr. Rao's vision of the direction of pediatric cardiology has led to his acceptance that a great part of serious congenital heart disease is now managed in the perinatal period. It is for this reason that he and Dr. Vidyasagar are collaborating in the editing and writing of "Perinatal Cardiology." In addition to editing this multi-authored text, Dr. Rao has himself contributed numerous chapters based not only on his broad experiences, but also on the contributions of so many other colleagues who provide well-referenced texts.

This book is written not only for the pediatric cardiologist but for all those specialists and subspecialists who participate in a programmatic approach to the child with congenital heart disease, from the embryologist to the pediatrician or family practitioner to the hands-on caregivers in the tertiary care setting. The term programmatic is stressed because the care of the child with a significant congenital heart defect requires a team approach; no single specialist is capable of delivering all of the care these babies require. In addition, many of these children have other congenital abnormalities that will require other organ system specialists to participate in their care. Only a team approach with one physician being the coordinator will lead to these children being able to live "normal" and productive lives. The coordinating specialty physician, typically the

pediatric cardiologist, can then take control after the critical perinatal period to navigate the child through the remainder of infancy, into childhood, adolescence, and even into adulthood. The bonding of child and family with his or her caregivers is one of the greatest pleasures a physician can enjoy. That joy is highly dependent, however, on the professional teamsmanship of those early days of development and life. I believe that Drs. Rao and Vidyasagar and their colleagues have succeeded in illuminating this approach.

*William B. Strong, MD,
Augusta, Georgia*

PREFACE TO THE FIRST EDITION

Developments such as the early detection of neonates with serious heart disease and their rapid transport to tertiary care centers, availability of highly sensitive noninvasive diagnostic tools, advances in neonatal care and anesthesia, progress in transcatheter interventional procedures and extension of complicated surgical procedures to the neonate and young infant have advanced to such a degree that almost all congenital cardiac defects can be diagnosed and “corrected”. The defects that cannot be corrected can be effectively palliated. Cardiac defects that were once fatal in infancy are now treatable and patients are surviving into adulthood. Because of the very optimistic prognosis of congenital heart defects, if diagnosed early on, a chapter devoted to the universal screening of all newborns using noninvasive pulse oximetry is included.

The last five decades have seen a great many advances, as mentioned above, resulting in the increased survival of infants with congenital cardiac lesions. These advances have occurred not only in the specialties of pediatric cardiology and pediatric cardiovascular surgery but also in several other disciplines such as neonatology, perinatology and ultrasonography. The growth of perinatology in tandem with neonatology has increased the survival of premature and extreme premature babies.

Advances in fetal echocardiography have enabled us to make in utero diagnoses of cardiac structural defects. The introduction of fetal surgery has led to successful in utero surgical correction of structural defects. Early postnatal diagnosis and advances in pediatric cardiac surgery supported by excellent postsurgical management by expert medical and nursing staff assure high survival in infants with many cardiac anomalies, including babies with hypoplastic left heart syndrome. Recent advances in medical and surgical therapy, particularly the application of “Fontan” principle, have markedly improved the long-term outlook of babies with single ventricle physiology. Palliative procedures to normalize the pulmonary blood flow (Blalock-Taussig or similar aorta-pulmonary shunt for patients with pulmonary oligemia, and pulmonary artery banding for patients with pulmonary plethora) and to relieve inter-atrial and/or inter-ventricular obstruction should be undertaken promptly. The Norwood

procedure or the Damus-Kaye-Stancel procedures are required for patients with single ventricle physiology. Staged total cavo-pulmonary connection (modified Fontan) to bypass the right atrium and right ventricle by bi-directional Glenn procedure initially, followed by extracardiac conduit diversion of inferior vena caval flow into the pulmonary arteries, appears to be the current procedure of choice in the surgical management of single ventricle lesions.

This book attempts to bring the readers up-to-date evidence-based information in three major areas of peri-neonatal cardiology. First, it provides an overview of the advances in the disciplines of Perinatology, Neonatology, Cardiology and Cardiac surgery in making early diagnosis and offering treatment options. Second, it describes the concept of a multidisciplinary approach to managing infants with congenital cardiac lesions. Finally, it provides evidence-based therapeutic approaches to successfully treat the fetus and the newborn with congenital cardiac lesions. Although every attempt was made to minimize the repetition, there are some areas, such as perinatal circulatory physiology and the management of babies with single ventricle physiology, that have had some degree of replication to preserve continuity of thought/discussion. Also, some issues are necessarily and completely neonatal in presentation, and they are presented for the sake of completeness.

The above discussed elements are important developments that obstetricians and pediatricians should be well aware of so that they can guide the prospective parents of infants with cardiac lesions to make the right decisions when faced with the diagnosis of an infant with congenital heart disease. In spite of the better prognostic outcome of infants with congenital heart defects, both parents and clinicians often face difficulties in making decisions in managing infants with critical congenital heart disease, raising ethical dilemmas; these are reviewed in a chapter of this book. Similarly, there is also a need for proper genetic counseling of parents undergoing a first-time experience of having a child with a congenital cardiac defect; this is discussed in another chapter.

For achieving excellence in cardiac care, however, close interaction and collaboration of the pediatric cardiologists with neonatologists, pediatricians and general/family practitioners (who care for children), anesthesiologists, pediatric intensivists, and cardiac surgeons is mandatory. The education of physicians caring for the newborn continues to be important in achieving optimal care for the neonate with heart disease. This book was designed

and produced with this in mind. We hope that this book will be useful not only to trainees, but also the Faculties in the Divisions of Pediatric Cardiology, Neonatology, Pediatric Cardiac Surgery and Pediatric Intensive Care. This would also serve as a resource to the Pediatric House-staff. Nursing and other para-medical staff in the Neonatal Intensive Care Unit, Pediatric Intensive Care Unit, and Pediatric Cardiac Intensive Care Unit and any pediatric cardiac unit will also find this book useful. The above discussions, we hope, will provide a fund of information to neonatologists, pediatricians and other physicians caring for newborns, which may help them provide better care for their babies.

*P. Syamasundar Rao
Dharmapuri Vidyasagar*

ACKNOWLEDGEMENTS TO THE FIRST EDITION

I have made generous use of case materials that I encountered over the years at the Medical College of Georgia, Augusta, Georgia; King Faisal Specialist Hospital and Research Center, Riyadh, Saudi Arabia; the University of Wisconsin, Madison, Wisconsin; Saint Louis University, Saint Louis, Missouri, and most recently at the University of Texas Medical School at Houston, Houston, Texas, in several chapters in this book. I wish to acknowledge the contributions of my pediatric cardiology, adult cardiology and cardiovascular surgery colleagues at these institutions and thank them for their patience and tolerance of many of my vagaries, particularly in my catheter-based interventional approaches.

It is of immense help to have Dr. Vidyasagar to help me edit this book; he brings a great neonatology perspective to our cardiology approaches. I sincerely thank Dr. Vidyasagar for co-editing the book with me; his contributions facilitated making this book more comprehensive.

Over the last four decades, I had the opportunity to train and guide several fellows and trainees and many of them not only contributed to the collected clinical materials, but also had stimulating queries which helped me to further focus on what is important. I also had the opportunity to take care of a number of patients and interacted with their parents, nurses and physicians. I thank these individuals for their willingness, courage and wisdom in participating in a number of clinical studies that I have undertaken; the knowledge so gained will serve generations of patients to come.

I would like to take this opportunity to thank the contributors of chapters in this book for their excellent reviews and perspective on the subjects they discussed. A number of echocardiographic pictures have been used as figures in many chapters of this book; a substantial portion of these studies were obtained at the Children's Memorial Hermann Hospital, Houston, Texas. I thank the sonographers for their diligence in securing high-quality pictures. A number of box diagrams of the heart illustrating the anatomy/physiology were reproduced from my publications in *Neonatology Today* and *Congenital Cardiology Today*. I sincerely thank Richard

Koulbanis, Publisher and Editor-in-Chief of *Neonatology Today* and *Congenital Cardiology Today* for granting us permission to reproduce these figures in this book.

P. Syamasundar Rao

CHAPTER 23

ANESTHESIA FOR THE NEONATE WITH CONGENITAL HEART DISEASE

NISCHAL K. GAUTAM, MD
AND RICHARD HUBBARD, MD

Introduction

Congenital cardiac anesthesiology is a dynamic and evolving subspecialty within the discipline of pediatric anesthesiology. The field has changed dramatically since the first pediatric heart surgeries were performed in children in the 1930s, when anesthesia consisted of a simple mask and single inhaled agent.¹ Today, specially trained anesthesiologists are intimately involved in all aspects of pediatric heart centers, from sedation for outpatient imaging to the most complex neonatal cardiac surgeries. The patient population encountered offers unique anesthetic challenges, both in terms of their age and the complexity of their cardiac and co-morbid diseases. These underlying challenges, and the management strategies to meet those challenges, are the subject of this chapter.

The Anesthesiologist's Role

When caring for neonates with congenital heart disease (CHD), the clinical goals of the anesthesiologist are multifaceted and, at times, contradictory. The priority must always be the safety and stability of the patient. While the surgical team focus on the completion of their procedure, the cardiac anesthesia team have to be comfortable with all aspects of critical care management, monitoring, and modifying the patient's hemodynamics. The state of anesthesia, which exists on a continuum from anxiolysis to general anesthesia, is another primary responsibility. The anesthetic depth achieved is typically guided by the invasiveness and length of the procedure involved. Analgesia is a different

but equally essential concern. In previous generations, pediatric providers claimed that neonates' immature neurologic development meant that they could not sense pain, and thus analgesic medications were withheld in neonates undergoing surgery.² This debate continued into the 1980s when researchers were able to show that the addition of opioids to the anesthetic regimen of neonates resulted in reduced catecholamine stress response and better clinical outcomes.³ Intraoperative anesthetic regimens must balance these competing goals.

Anatomic and Physiologic Challenges for the Anesthesiologist

The anatomic and physiologic characteristics of neonates are unique and present specific challenges for anesthesiologists. Specific organ systems are reviewed below.

Neurologic

The neonatal brain differs dramatically from that of adults and older children. It is anatomically larger and metabolically more active. Also, the blood-brain barrier shunts glucose, amino acids, and other nutrients into the central nervous system and away from the body. This metabolically demanding organ requires adequate and consistent blood oxygenation and flow to function and develop.⁴ Disrupted cerebral auto-regulation, which is often observed in premature neonates, can reduce cerebral blood flow and lead to adverse neurologic outcomes, including intracranial hemorrhage.⁵

Unfortunately, neonates with CHD are at particular risk for neurologic injury. Different forms of CHD may result in either reduced cerebral blood flow, reduced blood oxygenation, or both. The classic example of this neurologic vulnerability is hypoplastic left heart syndrome, in which there is a combination of decreased blood oxygenation and retrograde, ductal-dependent cerebral blood flow. Impaired brain development in some forms of CHD appears to start in utero and continues into the neonatal period. Fetuses with single-ventricle anatomy involving aortic obstruction demonstrate ultrasonographic evidence of reduced cerebrovascular resistance, which is a compensatory "brain sparing" physiologic response to impaired cerebral blood flow.⁶ In third-trimester fetuses with CHD, magnetic resonance studies demonstrate smaller brain volumes and abnormal metabolism compared to controls. Neonates with CHD who are